

Klinefelter Syndrome with Portal Vein Aneurysm: Case Report

Portal Ven Anevrizması Saptanan Klinefelter Sendromu Olgusu

İşıl Kayan Sarı¹, Ramazan Coşar², Sevdâ Yılmaz³, Hüseyin Demirci¹

¹ Antalya Research and Training Hospital, Endocrinology Department, Antalya, Turkey

² Kırıkkale University, Faculty of Medicine, Internal Medicine, Kırıkkale, Turkey

³ Kırıkkale University, Faculty of Medicine, Radiology, Kırıkkale, Turkey

⁴ Medica International Hospital, Endocrinology department, Ankara, Turkey

ABSTRACT

Klinefelter syndrome (KS) is the most common chromosomal disorder in men characterized by clinical features of hypogonadism and infertility. About 90% of cases have classically 47,XXY karyotype and the remaining have additional X or Y chromosomes, high grade aneuploidies or X chromosome structural abnormalities. Portal vein aneurysms are very rare. Reported cases are increasing due to use of modern imaging techniques in clinic practise. Here we report a 19-year-old man with KS who was admitted with complaints of abdominal pain, nausea and vomiting. Further investigations revealed 23 mm anechoic, saccular expansion in the left branch of the portal vein. It is well known that KS is associated with venous thromboembolic diseases including portal venous thrombosis, but association with portal vein aneurysm has not been previously reported.

Key Words: Portal vein aneurysm, klinefelter syndrome

Received: 07.26.2017

Accepted: 05.12.2017

ÖZET

Klinefelter sendromu (KS), hipogonadizm ve infertilite ile karakterize, erkeklerde en yaygın görülen kromozomal bozukluktur. Olguların yaklaşık % 90'ında klasik 47,XXY karyotipi, geri kalanlarında ise ek X veya Y kromozomu, yüksek dereceli aneuploidler veya X kromozomu yapısal anomaliileri bulunmaktadır. Portal ven anevrizmaları çok nadirdir. Klinik pratikte modern görüntüleme tekniklerinin kullanımı ile birlikte, bildirilen vaka sayıları artmaktadır. Burada karın ağrısı, bulantı ve kusma şikayetleri ile başvuran 19 yaşındaki KS'li bir erkek hasta sunmaktayız. Yapılan incelemelerde; portal venin sol dalında 23 mm'lik, anekoik, sakküler genişleme saptanmıştır. KS'nin portal ven trombozu da dahil olmak üzere venöz tromboembolik hastalıklarla ilişkili olduğu iyi bilinmektedir; ancak portal ven anevrizması ile ilişkisi daha önce bildirilmemiştir.

Anahtar Sözcükler: Portal ven anevrizması, klinefelter sendromu

Geliş Tarihi: 26.07.2017

Kabul Tarihi: 05.12.2017

INTRODUCTION

Klinefelter syndrome (KS) is the most common chromosomal disorder with an incidence of 1:500 male live births. It is characterized by clinical features of hypogonadism and infertility. About 90% of cases have classically 47,XXY karyotype and the remaining have additional X or Y chromosomes, high grade aneuploidies or X chromosome structural abnormalities (1).

Venous aneurysms (VAs) have been reported to occur in most major veins frequently in popliteal, jugular, or saphenous veins. Visceral VAs have been increasingly described in recent years probably due to increase in imaging. Portal vein aneurysm (PVA) is the most common site of visceral VA, representing fewer than 3% of all VAs (2-4). Less than 200 cases of PVAs have been reported since first discovered in 1956 by Barzilai and Kleckner (5,6). PVA is usually detected incidentally on imaging studies. Patients are frequently asymptomatic or have unrelated gastrointestinal complaints of abdominal pain or nausea that prompt abdominal imaging. Doppler ultrasound is the most widely used method for determining the size of an aneurysm and monitoring for expansion. Maximum portal vein diameter of 20 mm is the diagnostic standard for extrahepatic portal vein aneurysms and 9 mm is the diagnostic standard for intrahepatic ones (7).

In this report we describe a 19 year-old man with KS and incidentally detected PVA.

CASE REPORT

A 19-year-old man was admitted with the complaints of abdominal pain, nausea, and vomiting. He had recently been diagnosed with KS by chromosomal analysis, while being investigated for eunucoid appearance and gynecomastia. He had not yet received testosterone treatment. On physical examination, no abdominal tenderness was found, and liver and spleen was nonpalpable. Normal bowel sounds were present. The laboratory studies revealed: white blood cell counts, 6.600/mm³; hemoglobin level, 14.6 g/dL; AST, 18 U/L (0-35), ALT, 9 U/L (0-45); GGT 20 U/L (2-22); ALP 111 U/L (30-120); amylase 40 U/L (28-100); total bilirubin 1.47 mg/dL (0.3-1.2); direct bilirubin 0.39 mg/dL (0-0.2); glucose 97 mg/dL (74-106); creatinine 0.64 mg/dL (0.31-0.7); albumine 4.72 g/dL (3.5-5.2); CRP 1 mg/L (0.01-5); FSH 52.62 mIU/mL (1.5-12.4); LH 23.11 mIU/mL (1.7-8.6); total testosterone 3.28 ng/mL (1.75-7.81); estradiol 21.59 pg/mL (7.6-43); TSH 0.69 µU/mL (0.51-4.3). Chest and abdominal radiographs were normal. An abdominal ultrasound scan showed 23 mm anechoic, saccular expansion in the left branch of the portal vein (Figure. 1). Monophasic, turbulent venous flow was detected in aneurysmal dilatation by doppler ultrasonography (Figure. 2). There were no features of thrombosis, portal hypertension, chronic liver disease, pancreatic mass or pancreatitis. No aneurysmal change was noted in the arterial tree and there were no pathological findings in other intraabdominal organs.

This case was presented as a poster presentation in 17th European Congress of Endocrinology in Ireland, Dublin; 2015.

Address for Correspondence / Yazışma Adresi: İşıl Kayan Sarı, MD. Antalya Training and Research Hospital, Endocrinology and Metabolism Department, Soğuksu 07100 Antalya/Türkiye. E-mail: kalanisilay@gmail.com

©Telif Hakkı 2018 Gazi Üniversitesi Tıp Fakültesi - Makale metnine <http://medicaljournal.gazi.edu.tr/> web adresinden ulaşılabilir.

©Copyright 2018 by Gazi University Medical Faculty - Available on-line at web site <http://medicaljournal.gazi.edu.tr/>

doi:<http://dx.doi.org/10.12996/gmj.2018.22>

He was referred to perform oesophagogastroduodenoscopy and revealed pangastritis. His abdominal pain was attributed to gastritis.



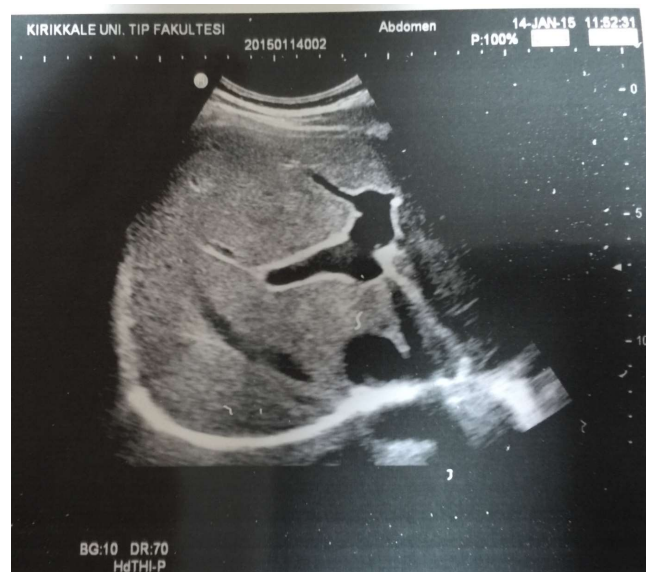

Figure 1. Anechoic, saccular expansion in the left branch of the portal vein



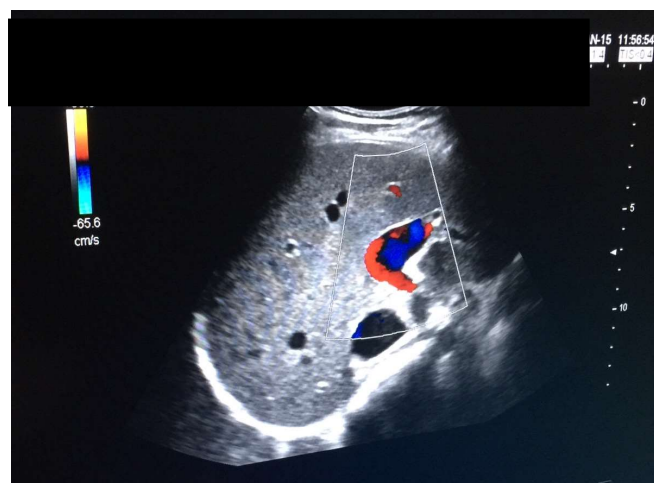

Figure 2. Doppler ultrasonography; monophasic, turbulent venous flow in aneurysmal dilatation

DISCUSSION

We have reported coexistence of KS and PVA in this paper. Patients with KS are at risk for a number of certain health problems including autoimmune disorders, venous thromboembolic disease, psychiatric disorders and connective tissue diseases (8,9). Intracranial aneurysms have been reported in KS (10,11). However; an association between KS and PVA was not previously reported. García González JP et al., previously reported a case of KS with atrial septal aneurysm. In this report; the aneurysm was thought to be related with connective tissue abnormality (12). Kasten R et al. and Ishihara K et al. previously reported cases of KS with mixed connective tissue disease and stated that low androgen level is the cause of connective tissue abnormality in KS (9,13).

PVAs are rare vascular anomalies. They are divided into two groups: acquired and congenital. Chronic liver disease, portal hypertension, pancreatitis, trauma and malignancies are included in acquired etiologies (14). Congenital PVA results from inherent weakness in the vessel wall. In our case, none of these acquired causes of PVA were present. The association of PVA and KS may be coincidental or related with connective tissue abnormalities. However the literature datas are not strong enough to declare this.

CONCLUSION

The association of KS with aneurysms is not clearly determined however connective tissue abnormalities secondary to androgen deficiency are accused. PVAs are usually asymptomatic. However in KS; it is important to early diagnosis of PVA to follow up the patient for the risk of portal vein thrombosis and the other complications including aneurysmal rupture, compression to adjacent organs and portal systemic shunts. More detailed studies are needed to determine the relationship between PVA and CS.

Conflict of interest

No conflict of interest was declared by the authors.

REFERENCES

1. Bojesen A, Juul S, Gravholt CH. Prenatal and postnatal prevalence of Klinefelter syndrome: a national registry study. *J Clin Endocrinol Metab* 2003; 88: 622-6.
2. Brock PA, Jordan PH, Jr., Barth MH, Rose AG. Portal vein aneurysm: a rare but important vascular condition. *Surgery* 1997; 121: 105-8.
3. Sfyroeras GS, Antoniou GA, Drakou AA, Karathanos C, Giannoukas AD. Visceral venous aneurysms: clinical presentation, natural history and their management: a systematic review. *Eur J Vasc Endovasc Surg*. 2009; 38: 498-505.
4. Gallego C, Velasco M, Marcuello P, Tejedor D, De Campo L, Frieria A. Congenital and acquired anomalies of the portal venous system. *Radiographics*. 2002; 22: 141-59
5. Barzilai R, Kleckner MS, Jr. Hemocholecyst following ruptured aneurysm of portal vein; report of a case. *AMA archives of surgery* 1956; 72: 725-7.
6. Laurenzi A, Ettorre GM, Lionetti R, Meniconi RL, Colasanti M, Vennarecci G. Portal vein aneurysm: What to know. *Dig Liver Dis*. 2015; 47: 918-23
7. Lee TP, Lu HC. Portal vein aneurysm: A case report and review of the literature. *Journal of Medical Ultrasound* 2009; 17: 57-62.
8. Campbell WA, Price WH. Venous thromboembolic disease in Klinefelter's syndrome. *Clin Genet* 1981; 19: 275-80.
9. Kasten R, Pfirrmann G, Voigtländer V. Klinefelter's syndrome associated with mixed connective tissue disease (Sharp's syndrome) and thrombophilia with postthrombotic syndrome. *Journal of the German Society of Dermatology : JDDG* 2005; 3: 623-6.
10. King JT Jr. Epidemiology of aneurysmal subarachnoid hemorrhage. *Neuroimaging Clin N Am* 1997; 7: 659-68.
11. Price WH, Clayton JF, Wilson J, Collyer S, De Mey R. Causes of death in X chromatin positive males (Klinefelter's syndrome). *J Epidemiol Community Health* 1985; 39: 330-6.
12. García González JP, Etreros Huerta J, Jiménez Escrig A, de Villar Sordo V. Aneurysm of the interauricular septum and Klinefelter's syndrome. *Rev Esp Cardiol* 1989; 42: 278-9.
13. Ishihara K, Yoshimura M, Nakao H, Kanakura Y, Kanayama Y, Matsuzawa Y. T cell abnormalities in mixed connective tissue disease complicated with Klinefelter's syndrome. *Internal Medicine (Tokyo, Japan)* 1994; 33: 714-7
14. Gaba RC, Hardman JD, Bobra SJ. Extrahepatic portal vein aneurysm. *Radiology Case Reports* 2009; 4: 291.