2010: Cilt 21: Sayı 1:

CARDIAC ARREST AS A RESULT OF ONE-WAY VALVE TYPE OBSTRUCTION OF THE ENDOTRACHEAL TUBE

Ahmet MAHLİ, Demet COŞKUN, Sibel ILICA, Hande ARPACI, Lale KARABIYIK

ABSTRACT:

In cases of sudden hypercapnia developing in a mechanically ventilated patient, obstruction of the endotracheal tube (ETT) should be suspected first at the outset. Herein we aimed to show that one-way valve type ETT obstruction is a major clinical event that can lead to patient morbidity and mortality in mechanically ventilated intensive care unit (ICU) patients. Case Report: A 74-year-old male who had coronary artery disease and diabetes mellitus and developed pneumonia after coronary by-pass surgery could not be extubated in the cardiovascular surgery unit and was sent to our ICU on the 35th day of the postoperative period. After 12 hours, the patient had developed bradycardia and cardiac arrest. The patient underwent approximately 40 minutes of cardiopulmonary resuscitation (CPR) prior to recovery. However, PaCO, and PaO, were 116 and 83 mmHg respectively. Lung sounds were not heard on auscultation bilaterally. With these findings, pneumothorax was suspected due to rib fractures that developed after CPR and anterior midclavicular thoracentesis was performed with 2nd intercostal access bilaterally. Three milliliters of hemorrhagic material containing air was aspirated totally. Thirty minutes after thoracentesis, a chest X-ray showed pneumothorax bilaterally; thus a bilateral chest tube was placed. In the 90th minute, ventilation could not be achieved either by respirator or bag-valve device and then the ETT was changed and a large plug was detected. After reintubation vital signs and blood gases returned to normal limits. Conclusion: In this case we thought that the suctioning tubes had pushed the plug into the trachea and caused diagnostic difficulties. For patients who are on long-term ventilatory support, humidification systems must be used. If the patients develop sudden ventilation difficulti-es, the ETT must be changed before the other procedures.

Key Words: Intubation, Complication, Obstruction, Hypoxia

ENDOTRAKEAL TÜPÜN TEK YÖNLÜ VALV TİPİ OBSTRÜKSİYONU SONUCU GELİSEN KARDİYAK ARREST ÖZ:

Mekanik ventile edilen bir hastada ani hiperkarbi gelişmesi durumunda ilk süphe edilmesi gereken endotrakeal tüpün obstrüksiyonu olmalıdır. Biz burada; tek yönlü valv tipi endotrakeal tüp obstrüksiyonunun, mekanik ventile edilen yoğun bakım ünitesi (YBÜ) hastasında mortalite ve morbiditeye neden olabileceğini vurgulamak istedik. Olgu Sunumu: 74 yaşında özgeçmisinde koroner arter hastalığı, hipertansiyon ve diyabeti olan erkek hasta, koroner bypass operasyonundan sonra pnömoni ve postoperatif ensefalopati gelişmesi üzerine kardiyovasküler cerrahi ünitesinde extübe edilemeyip, postoperatif 35.gün YBÜ'mize devredildi. On iki saat sonra bradikardi ve kardiyak arrest gelisti, yapılan kardiyopulmoner resusütasyona (KPR) 40.dakikada cevap alındı. Bununla birlikte PaCO, ve PaO2 sırasıyla 116 ve 83 mmHg idi. Oskültasyonda bilateral olarak akciğer sesleri duyulmuyordu. Bu bulgularla, KPR sırasında olusan kot kırıklarının pnömotoraksa yol açtığı düsünülerek, bilateral olarak anterior mid-klavikular vaklasımla 2. interkostal aralıktan torasentez vapıldı. Hava ile karışık 3 ml hemorajik materyal aspire edildi. Torasentezden 30 dakika sonra, akciğer grafisinde bilateral pnömotoraks gözlendi ve bilateral göğüs tüpü yerleştirildi. Doksanıncı dakikada ventilasyon ne mekanik ventilatör ne de ambu ile sağlanamadı ve endotrakeal tüp değistirildi, büyük bir tıkaç olduğu görüldü. Reentübasyondan sonra vital bulgular ve kan gazı değerleri normal limitlere geri döndü. Sonuç: Bu olguda; aspirasyon sondalarının, tıkacı trakeada ileri ittiğini ve tanıyı güçlestirdiğini düsünüyoruz. Özellikle uzun dönem mekanik olarak ventile edilen hastalarda humidifikasyon sistemleri kullanılmalıdır. Bu olguda olduğu gibi, aniden ventilasyonda güçlük gelişirse, diğer işlemlerden önce endotrakeal tüp değistirilmelidir

Anahtar Kelimeler: Entübasyon, Komplikasyon, Obstrüksiyon, Hipoksi

Gazi Üniversitesi Tıp Fakültesi Anesteziyoloji ve Reanimasyon A.D. Ankara, Türkiye

INTRODUCTION

Partial obstruction of the endotracheal tube (ETT) is a notorious problem for ventilator dependent patients, and detecting narrowing of the ETT or the circuit is essential with respect to patient safety and prevention of prolonged mechanical ventilation resulting from ETT induced increased work of breathing. Pneumomediastinum, pneumothorax, subcutaneous emphysema, and interstitial emphysema are well-known complications of mechanical ventilation, thought to be associated with regional or localized alveolar hyperinflation.

In cases of sudden hypercapnia developing in a mechanically ventilated patient, obstruction of the ETT should be suspected first. In this paper we aimed to show that one–way valve type partial ETT obstruction is a major clinical event that can lead to patient morbidity and mortality in mechanically ventilated intensive care unit (ICU) patients.

CASE REPORT

A 74-year-old male who had coronary artery disease and diabetes mellitus and developed pneumonia after coronary by-pass surgery could not be extubated in the cardiovascular surgery unit and was sent to the ICU on the 35th postoperative day. The patient developed bradycardia and cardiac arrest in the 12 hours after admittance to the ICU. He responded well to CPR after 40 minutes. Catheter suctioning of the ETT using a small amount of saline lavage yielded moderate amounts of tenacious secretions and some improvement in respiratory status. Peak inspiratory pressure (PIP) remained between 15 and 25 cm H₂O. Arterial blood gas values revealed a pH of 7.19, PCO, of 116 mmHg, and PO, of 83 mmHg. Bilateral breath sounds were absent in auscultation. With these signs, pneumothorax due to rib fractures was suspected and bilateral anterior mid-clavicular thoracentesis was performed with second intercostal access. Three milliliters of hemorrhagic material containing air was aspirated in total. Arterial blood gas values revealed a pH of 7.03, PCO2 of 101 mmHg, and PO, of 133 mmHg at this time. A chest X-ray taken 30 min after the thoracentesis demonstrated bilateral pneumothorax and a chest tube was inserted bilaterally. Ninety minutes after the insertion of the chest tube, ventilation became difficult and there was a sudden increase in PIP to 40-45 cm H²O. Manual ventilation with the patient disconnected from the ventilator circuit was again difficult even after deflating the ETT cuff. The patient was emergently extubated and reintubated. Hypotension improved with administration of epinephri-

GAZİTIP DERGİSİ 21 (1), 2010

ne and dopamine after further volume repletion. Examination of the removed ETT figure revealed a mass of dried secretions and coagulated blood adherent to the internal wall of the ETT, adjacent to and occluding the Murphy eye. The mass extended beyond the end of the tube in a mobile fashion capable of intermittently occluding the distal ETT port in a one-way valve manner. The patient responded with a prompt return to baseline vital signs and PIP.

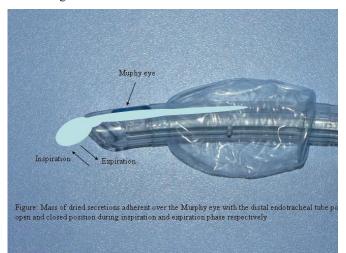

DISCUSSION

Endotracheal tube narrowing and obstruction can be important causes of morbidity among mechanically ventilated patients. More gradual narrowing of the ETT lumen can be insidious and clinically unrecognized.

Endotracheal tube obstruction can be caused by a wide variety of mechanisms. These include tube kinking, cuff herniation, and tube delamination, especially with the use of nitrous oxide in laminated, wire-reinforced endotracheal tubes. A wide variety of foreign bodies have also been reported to cause ETT obstruction, including nasal turbinates avulsed during nasotracheal intubation, surgical tape, dried lubricant, a broken endotracheal tube stylet sheath and retained plastic debris from the manufacturing of the Murphy eye. Other conditions, such as formation of endobronchial mucous plugs or blood clots, tension pneumothorax, massive aspiration, or acute bronchospasm, may be included in the differential diagnosis of a ventilated patient who suddenly becomes difficult to ventilate and has high PIP. An attempt to pass a suction catheter down the ETT to clear an obstruction and other causes of increased PIP are reported .

Higher degrees of sudden ETT obstruction represent a medical emergency and should be treated immediately. These situations are almost always detected by the traditional warning signs of ETT obstruction. In contrast, lower grades of obstruction caused by formation of biofilm or adherence of secretions to the inner surface of the tube may go unrecognized. It is important that simple tools be developed to identify these situations at the bedside so that patients can be treated promptly, thus reducing morbidity.

Kinking of tubing or blocking of the ETT by thick secretions

or similar emergencies would certainly not go undetected with peak monitoring. The mucous inside the ETT can dry out and reduce its inner diameter dramatically without causing the typical sound that might help to identify partial obstruction by auscultation. Not until narrowing is extreme will PIP increase with volume-controlled ventilation, while with pressure-controlled ventilation inspiratory volume will eventually decrease.

One-way valve type ETT obstruction by a mucous plug may not cause a problem on inspiration but may cause expiratory difficulties. On inspiration, the plug moved away from the ETT, allowing gas passage into the lung. On expiration, the plug moved back to the end of the tube, blocking the tube lumen and preventing passage of expired gas out of the lungs. The repeated one-way valve action of this mass resulted in pulmonary hyperinflation and consequent barotrauma, as manifested by a tension pneumothorax and subcutaneous emphysema.

In our case, a mass of dried secretions and clotted blood was adherent inside the tube, completely occluding the Murphy eye. The remainder of the dried secretions and clot extended beyond the tip of the ETT. The large diameter and mobility of this mass allowed it to open and close over the distal ETT port. PIP would move the mass away from the distal port, allowing inspiratory flow to occur and then expiratory pressure distal to the ETT would push the mass into the distal port, occluding expiratory flow.

Normally this type of obstruction causes sudden increases in PIP and leads to increased positive end-expiratory pressure (PEEP) and progressively more difficult ventilation. Eventually venous return is compromised and blood pressure can decrease. These complications were seen in our patient because the obstruction was not quickly removed. Whenever airway obstruction is suspected in an intubated patient, prompt, thoughtful intervention is necessary to locate and relieve the obstruction. Appropriate actions will depend on factors including the degree of obstruction (complete versus partial), anticipated difficulty of ventilation and reintubation, and availability of equipment. By utilizing physical examination findings, manual ventilation, a suction catheter, and by deflating the endotracheal cuff the problem should be localizable to the patient, the ETT, the cuff, or the ventilator circuit.

Due to the lack of an appropriate and dedicated monitoring and alarm system, partial obstruction of the ETT is a frequently overlooked and underestimated phenomenon in patients on respiratory support although it may become significant as early as within the first 24 h after intubation.

CONCLUSION

We thought that in our case the rigid suctioning tubes had pushed the plug into the trachea and caused diagnostic difficulties. In patients who are on long-term ventilatory support, humidification systems must be used. The most straightforward action would be to remove the occluded ETT, manually ventilate the patient with a bag-valve-mask device, and reattempt intubation before the other invasive procedures in patients who develop sudden ETT obstruction. Correspondence Adress: Demet ÇOŞKUN

Gazi Üniversitesi Tıp Fakültesi Anesteziyoloji ve Reanimasyon A.D. Ankara, Türkiye

Tel: 0 312 202 41 66 E-Mail: dcoskun@gazi.edu.tr

REFERENCES

1. Shah C, Kollef MH. Endotracheal tube intraluminal volume loss among mechanically ventilated patients. Crit Care Med. 2004;32:120-5.

2. Petersen GW, Baier H. Incidence of pulmonary barotrauma in a medical I.C.U. Crit Care Med 1983;11:67-9.

3. Russomanno JH, Brown LK. Pneumothorax due to ballvalve obstruction of an endotracheal tube in a mechanically ventilated patient. Chest 1992;101:1444-5.

4. Hosking MP, Lennon RL, Warner MA. Endotracheal tube obstruction: recognition and management. Milt Med 1989;154:489-91.

5. Munson ES, Stevens DS, Redfern RE. Endotracheal tube obstruction by nitrous oxide. Anesthesiology 1980; 52:275-6.

6. Ripley JF, McAnear JT, Tilson HB. Endotracheal tube obstruction due to impaction of the inferior turbinate. J Oral Maxillofac Surg 1984;42:687-8.

7. Zmyslowski WP, Kam D, Simpson GT. An unusual cause of endotracheal tube obstruction. Anesthesiology 1989;70:833.

8. Harrington JF. An unusual cause of endotracheal tube obstruction. Anesthesiology 1984;61:116-7.

9. Shlamovitz GZ, Halpern P. Delayed obstruction of endotracheal tubes by aspirated foreign bodies: report of two cases. Ann Emerg Med 2004;43:630-3. 10. Kawati R, Vimlati L, Guttmann J, et al. Change in expiratory flow detects partial endotracheal tube obstruction in pressure-controlled ventilation. Anesth Analg 2006;103:650-7.

11. Tung A, Morgan SE. Modeling the effect of progressive endotracheal tube occlusion on tidal volume in pressurecontrol mode. Anesth Analg 2002;95:192-7.

12. Kawati R, Lattuada M, Sjostrand U, et al. Peak airway pressure increase is a late warning sign of partial endotracheal tube obstruction whereas change in expiratory flow is an early warning sign. Anesth Analg 2005;100:889-93.

13. Boque MC, Gualis B, Sandiumenge A, et al. Endotracheal tube intraluminal diameter narrowing after mechanical ventilation: use of acoustic reflectometry. Intensive Care Med 2004;30:2204-9.

14. Adair CG, Gorman SP, Feron BM, et al. Implications of endotracheal tube biofilm for ventilator-associated pneumonia. Intensive Care Med 1999; 25:1072-6.

15. Feldman C, Kassel M, Cantrell J, et al. The presence and sequence of endotracheal tube colonization in patients undergoing mechanical ventilation. Eur Respir J 1999;13:546-51.

16.Villafane MC, Cinnella G, Lofaso F, et al. Gradual reduction of endotracheal tube diameter during mechanical ventilation via different humidification devices. Anesthesiology 1996;85:1341-9.

17. Schumann S, Lichtwarck-Aschoff M, Haberthur C, et al. Detection of partial endotracheal tube obstruction by forced pressure oscillations. Respir Physiol Neurobiol 2007;155:227-33.

18. Zar HA, Wu WW. The inability to detect expired carbon dioxide after endotracheal intubation as a result of oneway valve obstruction of the endotracheal tube. Anesth Analg 2001; 93 :971-2.