Radiotherapy Induced Achalasia-like Esophageal Motor Disorder

Radyoterapiye Bağlı Gelişen Akalazya Benzeri Özofagiyal Motor Bozukluk

Mustafa Cengiz¹, Şükran Ülger², İbrahim Doğan³, Hüseyin Bora², Selahattin Ünal³

¹ Dr. A. Y. Ankara Oncology Training and Research Hospital Department of Gastroenterology Ankara, Turkey

² Gazi University Faculty of Medicine, Department of Radiation Oncology Ankara, Turkey

³ Gazi University Faculty of Medicine, Department of Gastroenterology Ankara, Turkey

ABSTRACT

Achalasia is known as a neuromuscular disease caused by various reasons. A 59 year-old man was diagnosed with tongue base carcinoma. He underwent tumor excision and lymph node dissection. Due to the close surgical margin and muscle invasion, adjuvant chemoradiation was applied. Fifty Gray (Gy) radiation dose was prescribed to the neck lymph nodes and supraclavicular fossa; and 50 Gy radiation dose was applied to the surgical bed with an additional 10 Gy boost dose. One month after the end of the chemoradiation, the patient came with deglutition disorder. We performed an upper gastrointestinal endoscopy and high-resolution manometric study. High amplitude simultaneous pressure waves which were typical for vigorous achalasia were seen on esophageal manometry. Care should be taken about the possibility of some rare esophageal motility disorders after the chemoradiation therapy especially in the early period.

Key Words: Achalasia, deglutition, deglutition disorder, manometric study, radiotherapy.

Received: 07.10.2013

Accepted: 05.05.2014

ÖZET

Akalazya değişik faktörlerin neden olduğu nöromüsküler bir hastalık olarak bilinir. Elli dokuz yaşında erkek hasta dil kökü karsinomu tanısı aldı. Hastaya tümör eksizyonu ve lenf nodu disseksiyonu uygulandı. Yakın cerrahi sınır ve kas invazyonu nedeniyle hastaya adjuvan kemoradyasyon tedavisi uygulandı. Boyun lenf nodlarına ve supraklaviküle fossaya 50 Gray (Gy) ve cerrahi alanına 50 Gy radyasyon uygulandı ayrıca 10 Gy boost radyasyon dozu uygulandı. Kemoradyasyon bitiminden bir ay sonra hasta bozukluğu şikayeti ile başvurdu. Bunun üzerine hastaya üst gastrointestinal sistem endoskopisi ve yüksek çözünürlüklü manometrik çalışma uyguladık. Özofagiyal manometrik çalışmada vigorous akalazya için tipik olan yüksek amplitüdlü koordine olmayan simültane basınç dalgalarının varlığı tespit edildi. Kemoradyoterapi sonrası özellikle erken dönemde özofagiyal motor fonksiyon bozukluklarının ortaya çıkabileceğine dikkat edilmelidir.

Anahtar Sözcükler: Akalazya, yutma, yutma bozukluğu, manometrik çalışma, radyoterapi.

Geliş Tarihi:10.07.2013

Kabul Tarihi: 05.05.2014

INTRODUCTION

Achalasia is characterized as a failure of relaxation of the lower esophageal sphincter and reduced motor activity in the body of the esophagus, manometrically. If there are nonperistaltic, spastic contractions in the esophageal body, the disease is referred to as vigorous achalasia which was more recently also named as spastic achalasia (1). Pathophysiologically, it is the degeneration of the plexus myentericus resulting in a lack of inhibitory neurons needed for coordination of lower esophageal sphincter's relaxation and peristaltic contractions of the body of the esophagus. Histological studies demonstrated the reduction or the absence of the myenteric plexus consisting of ganglion cells (2). Achalasia can be classified as primary and secondary. The time of onset, age, the duration of symptoms and weight loss are used to differentiate these two entities. There are many causes of secondary achalasia. Radiation therapy is one of the least common of secondary causes. Radiation exposure can denervate ganglionic cells of myenteric plexus and cause achalasia like syndrome (3). In this context, we report a case to demonstrate an achalasia-like motor disorder of esophageal motility caused by 60 Gy radiation therapy to the neck for tongue base carcinoma. This presentation is extremely rare and unusual. And also we decided to call attention to the point that deglutition disorders caused by motor dysfunction can be seen immediately after radiotherapy as reported in this case.

CASE REPORT

A 59 year-old man was admitted to the hospital with a hard and big tongue base mass. Multiple biopsies were taken from the mass and histopathology revealed a tongue base adenoid cystic carcinoma, which developed from the posterior part of the tongue and progressed anteriorly. The patient underwent wide local excision and neck lymph node dissection. The pathologic specimen showed close surgical margin and muscle invasion. Perineural invasion and angiolymphatic invasion were positive.

Address for Correspondence / Yazışma Adresi: Mustafa Cengiz, MD Dr. A.Y. Ankara Oncology Training and Research Hospital Department of Gastroenterology Mehmet Akif Ersoy Mahallesi 13. Cadde No: 56 Demetevler, Yenimahalle Ankara, Turkey Phone: +903123360909 Fax: 0 312 334 03 52 E-mail:drmustafacen@gmail.com

©Telif Hakkı 2014 Gazi Üniversitesi Tıp Fakültesi - Makale metnine http://medicaljournal.gazi.edu.tr/ web adresinden ulaşılabilir. ©Copyright 2014 by Gazi University Medical Faculty - Available on-line at web site http://medicaljournal.gazi.edu.tr/ doi: http://dx.doi.org/10.12996/gmj.2014.33

GMJ 2014; 25: 112-113

There were 22 reactive lymph nodes and no metastatic lymph node. According to the unfavorable prognostic factors adjuvant concurrent chemoradiation was applied. Three dimensional conformal radiation therapy planning was performed. Surgical bed was irradiated with a total dose of 50Gy and an additional 10 Gy boost was prescribed to the tumor bed. The total dose of neck and supraclavicular fossa was stopped at 50 Gy due to the uninvolved lymph nodes. Daily applied fraction dose was 2 Gy. Esophageal minimum and maximum doses were 1.8 Gy and 48.86 Gy, respectively. The esophageal mean dose was 32.17 Gy. The percent volume of esophagus receiving 45 Gy (V45) and the percent volume of esophagus receiving 40 Gy (V40) were 35% and 56%, respectively. The radiotherapy course continued for one and a half month. By this time he had no deglutition disorder and no local-regional recurrence. One month after the end of the chemoradiation the patient was referred to the department of gastroenterology with the painful deglutition disorder for both liquid and solid foods, and subsequently his condition became more severe by the onset time. His daily-life was restricted by the progressive deglutition disorder. And his quality of life was deteriorated by this disorder. On admission there was an unintentional weight loss despite the patient's good appetite. An upper gastrointestinal endoscopy was applied. There were normally functioning esophagogastric junction and a mildly dilated esophagus with no evidence of esophagitis, stricture or tumor. Esophageal high-resolution manometry was performed. An achalasia like motor disorder was detected with uncoordinated, high amplitude and simultaneous contractions of the body of esophagus in all of the swallows. However, lower esophageal sphincter pressure and its relaxation were normal as shown in the Figure 1.

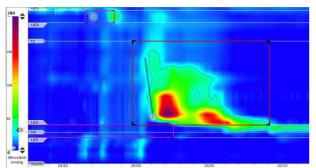

Figure 1. Uncoordinated, high amplitude and simultaneous contractions of the body of esophagus in all of the swallows.

The uncoordinated and simultaneous contractions of the body of esophagus and the loss of the normal peristaltism caused deglutition disorder in this patient. We think that radiotherapy acutely denervated ganglion cells of the myenteric plexus. After the end of the chemoradiation, deglutition disorder occurred in only one month. He had no complaint and had a routine endoscopic examination with normal findings before the radiation therapy.

DISCUSSION

Achalasia is a disorder which classically means a failure of relaxation and aperistaltism. Achalasia can be classified as primary and secondary. These can be differentiated based on the onset of symptoms. The combination of onset in older age (50 years), shorter duration symptoms (<1 year), and significant weight loss are important factors for the diagnosis of secondary achalasia. Primary achalasia makes up most of the (nearly 90%) achalasia diagnosed patients. Secondary achalasia consists of Chagas disease, pseudoachalasia, post surgical and autoimmune disorders, infections, malign disease etc.. Clinical features of idiopathic achalasia closely mimic achalasia secondary to radiotherapy and also may have the same manometric features. Secondary achalasia has been reported with a wide variety of tumours such as stomach or pancreatic adenocarcinoma. Also hepatocelular carcinoma can cause secondary achalasia (4).

Mechanisms underlying the pathogenesis of radiation-induced gastrointestinal damage are still under investigation. Epidermal growth factors, interleukins, and tumor necrosis factors have also being implicated in the pathology of the effects of radiotherapy on esophagus (5). Histologic studies of the esophagus of irradiated patients have demonstrated epithelial thickening, chronic inflammation, fibrosis of the submucosa and muscularis propria, and rarely chronic ulceration (6).

Cengiz et al. Radiotherapy induced achalasia

Late term effects of radiation therapy often manifest as dysphagia, altered motility due to fibrosis or muscular damage possibly with accompanying nerve injury. Examination of the esophagus may show strictures as well as disruption of peristalsis at the level of the irradiated esophagus with uncoordinated and non-peristaltic waves above and below the irradiated region. Abnormal peristalsis has been reported 1 to 3 months after the treatment completion (7). Also, as in our case, a high-resolution manometry is used to demonstrate uncoordinated and simultaneous contractions of the body of esophagus caused by radiotherapy in the first month. Development of radiation-related late complications are dose dependent, and the dose, at which 5% of patients will develop late complications within five years after the end of the radiation therapy, has been estimated to be 60 Gy when one third of the length of the esophagus is irradiated (8). As in this case radiotherapy mainly affected the body of the esophagus.

Regardless of excitatory ganglion neuron impairment, inhibitory ganglion neuron dysfunction is an early manifestation of achalasia, and these neurons mediate inhibition and ordered extension of esophageal peristaltism (9). Reduction of peristaltism is a result of the affected neurons. This can be a clue to explain the physiologic abnormalities of achalasia. Impaired inhibitory innervations of the smooth muscles of the esophagus above the lower esophageal sphincter is difficult to demonstrate because of the absence of resting tone in this region. When smooth muscles are affected, contraction force decreases, but coordination and peristaltism are not impaired. Smooth muscles are not likely to be affected.

We ruled out all the reasons that can cause secondary achalasia by upper gastrointestinal endoscopy and a magnetic resonance imaging (MRI) of the abdomen. And there was no other cause for deglutition disorder. On the other hand our patient was older than those with typical idiopathic achalasia onset and had shorter duration of dysphagia and unintentional weight loss just after the radiation therapy although his primary carcinoma was under control. In the present case, dysphagia due to achalasia like motor disorder was probably caused by 60Gy radiation given for tongue base carcionoma. Irradiation and chemotherapy might denervate myenteric plexus for developing dysphagia in a short time. We thought that the effects of radiotherapy may not reach the lower esophageal sphincter but by that time radiotherapy will subsequently affect lower esophageal sphincter.

CONCLUSION

Through a demonstration of a case we propose that 60 Gy radiation can cause esophageal motor disorder and care should be taken for this condition. Esophageal neurons of myenteric plexus can be denervated from the body to the lower sphincter of the esophagus.

Conflict of Interest

No conflict of interest was declared by the authors.

REFERENCES

1. Pandolfino JE, Kwiatek MA, Nealis T et al. Achalasia: anew clinically relevant classification by high-resolution manometry. Gastroenterology 2008; 135: 1526-33.

2. Duntemann TJ, Dresner DM. Achalasia-like syndrome presenting after highly selective vagotomy. Dig Dis Sci 1995;40: 2081-3.

3. O'Rourke IC, Tiver K, Bull C et al. Swallowing performance after radiation therapy for carcinoma of the esophagus. Cancer 1988; 61: 2022-6.

4. Tucker HJ, Snape WJ, Jr., Cohen S. Achalasia secondary to carcinoma: manometric and clinical features. Ann Intern Med 1978; 89: 315-8.

5. Herskind C, Bamberg M, Rodemann HP. The role of cytokines in the development of normal-tissue reactions after radiotherapy. Strahlenther Onkol 1998; 174: 12-5.

6. Berthrong M, Fajardo LF. Radiation injury in surgical pathology. Part II. Alimentary tract. Am J Surg Pathol 1981; 5: 153-78.

7. Coia LR, Myerson RJ, Tepper JE. Late effects of radiation therapy on the gastrointestinal tract. Int J Radiat Oncol Biol Phys 1995; 3: 1213-36.

8. Emami B, Lyman J, Brown A, Coia L et al. Tolerance ofnormal tissue to therapeutic irradiation. Int J Radiat Oncol Biol Phys Physics 1991; 21: 109-22.

9. Aggestrup S, Uddman R, Sundler F et al. Lack of vasoactive intestinal polypeptide nerves in esophageal achalasia. Gastroenterology 1983; 84: 924-7.